HUMAN ANATOMY IN PICTURES

By BEDAR A FIROZE M.Sc. B.Ed.

Illustrations : FIROZE

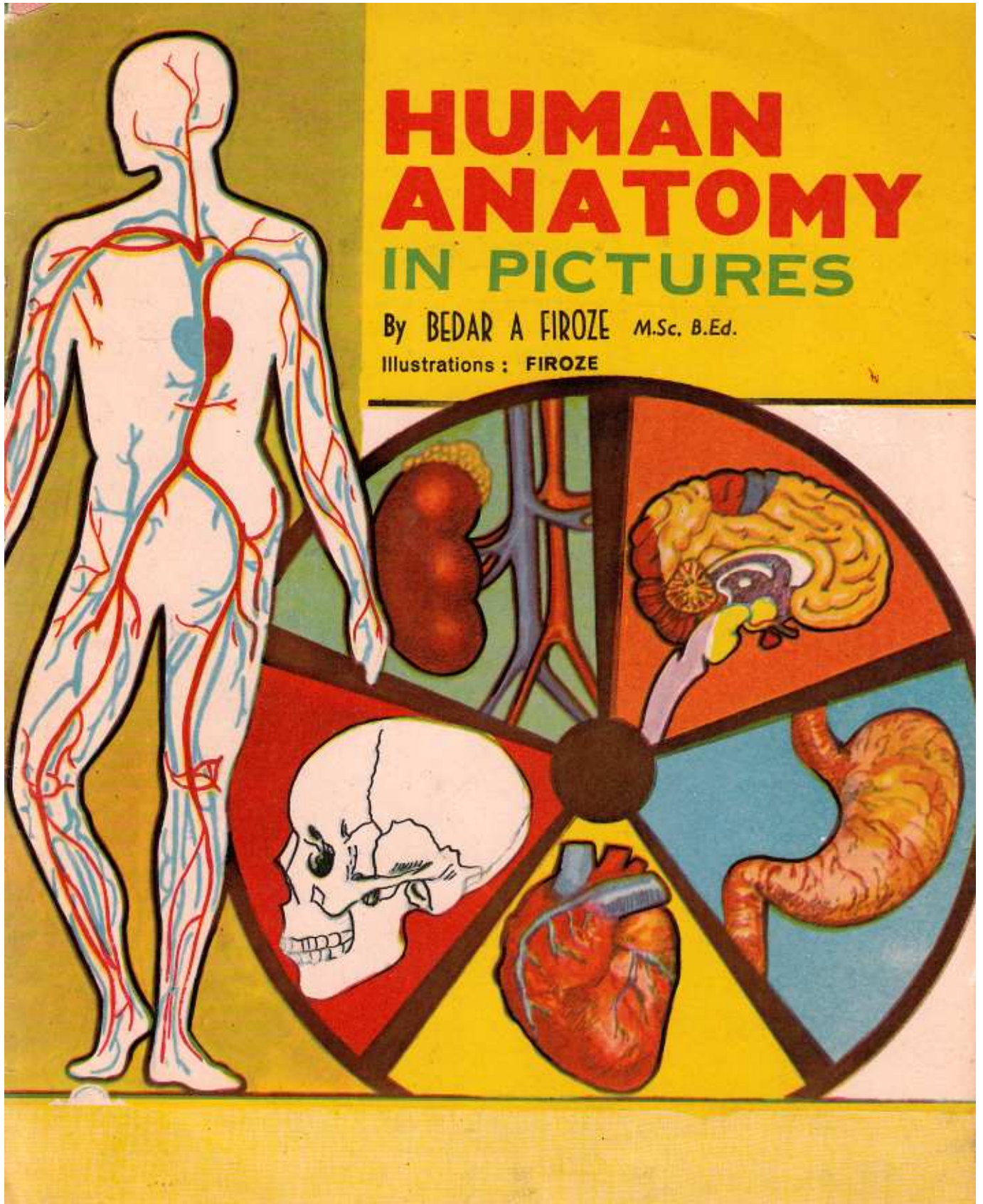

SKELETON



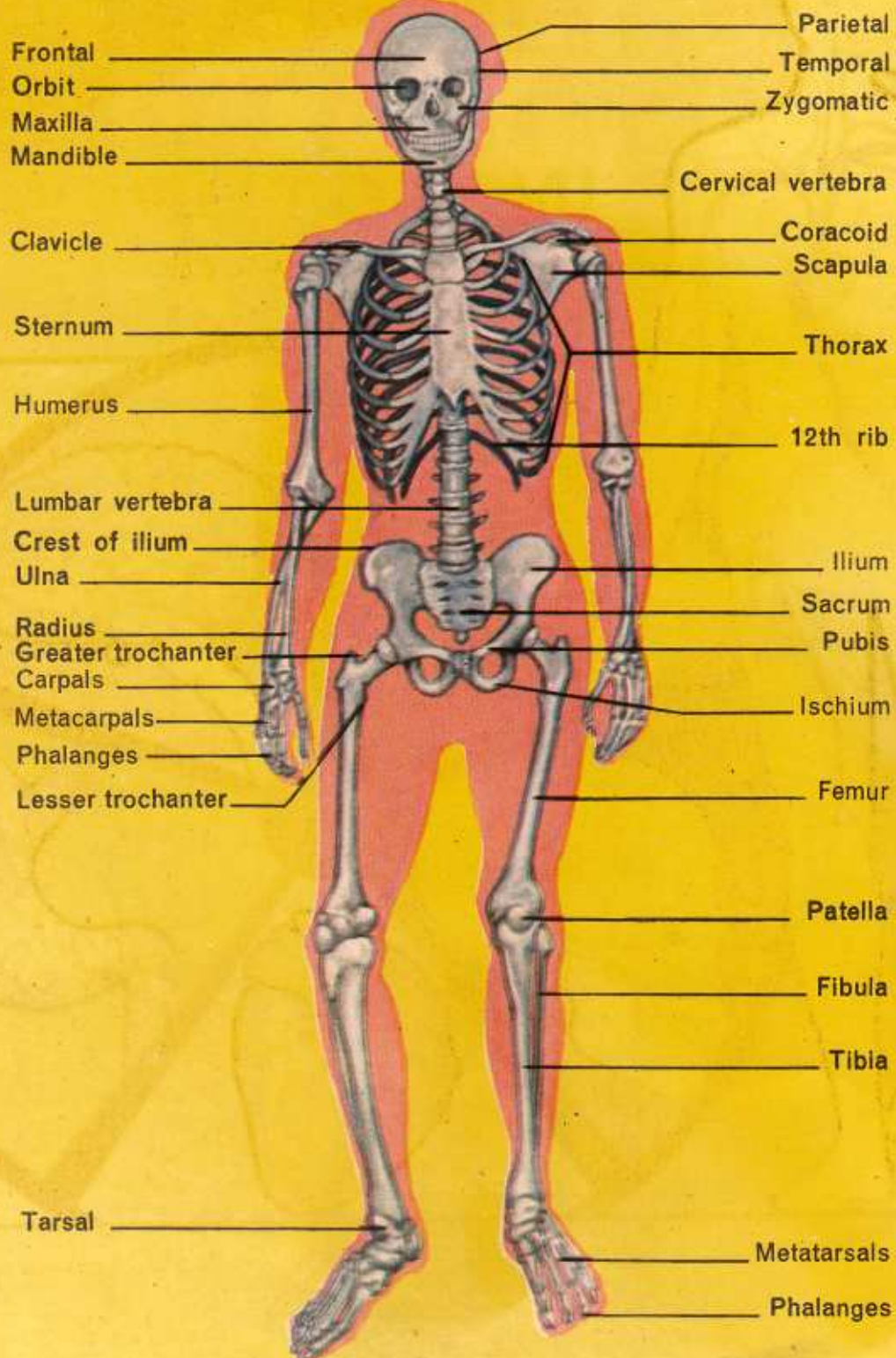

SKULL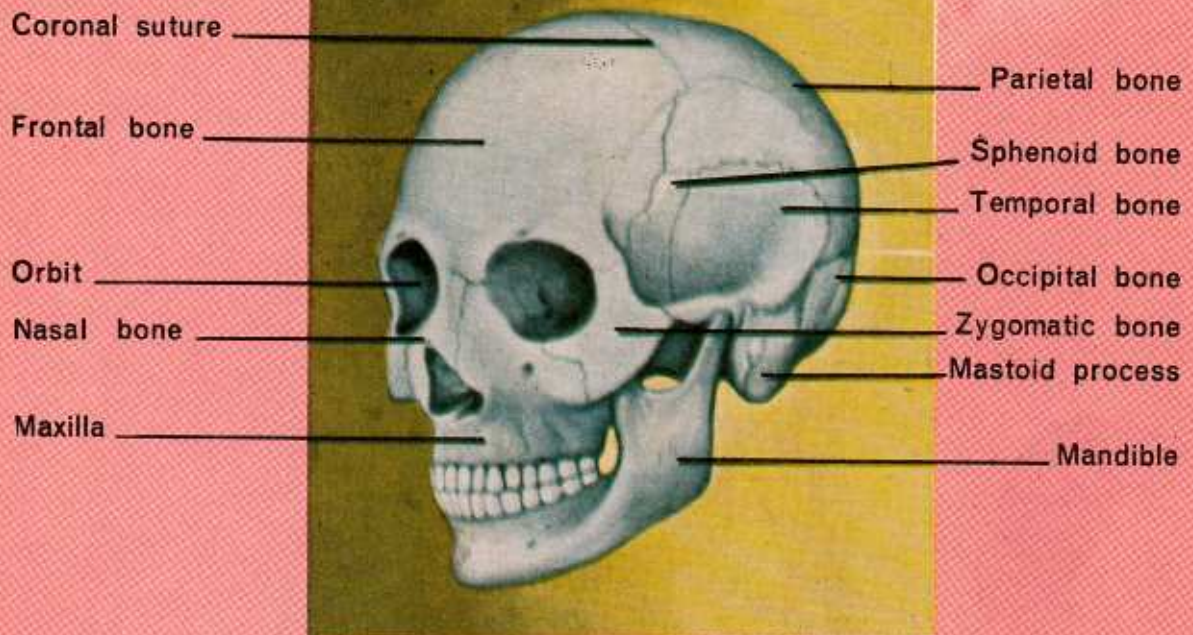 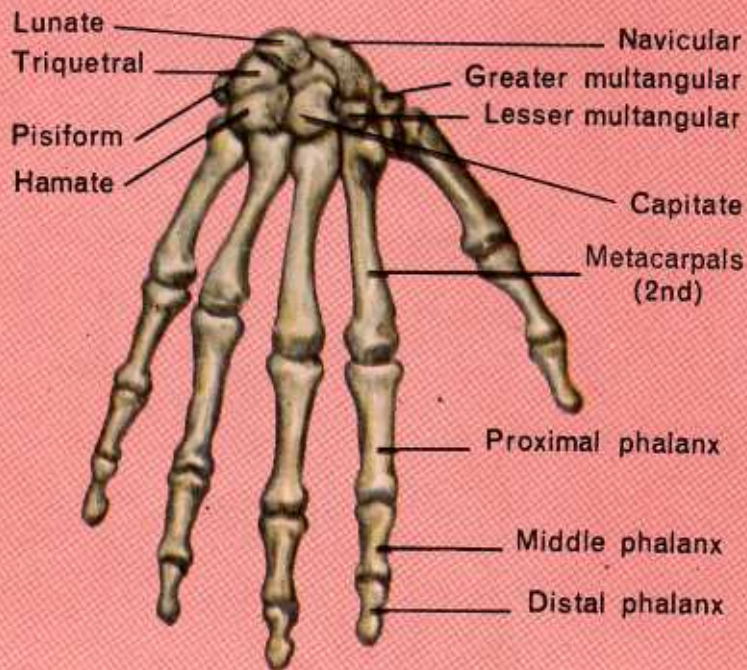 BONES OF RIGHT HAND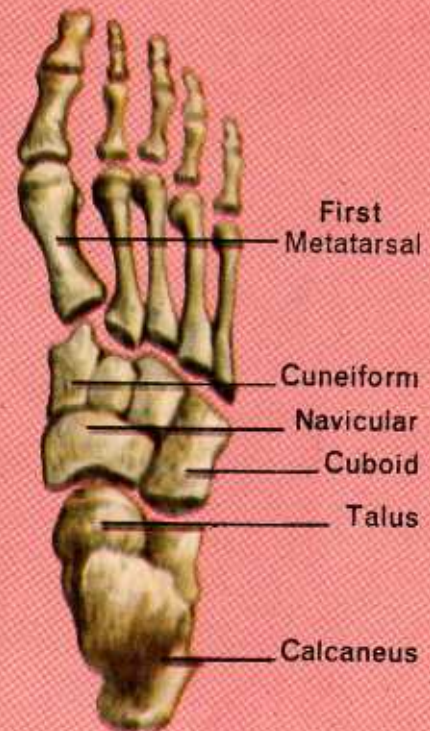 BONES OF RIGHT FOOT

MUSCULAR SYSTEM

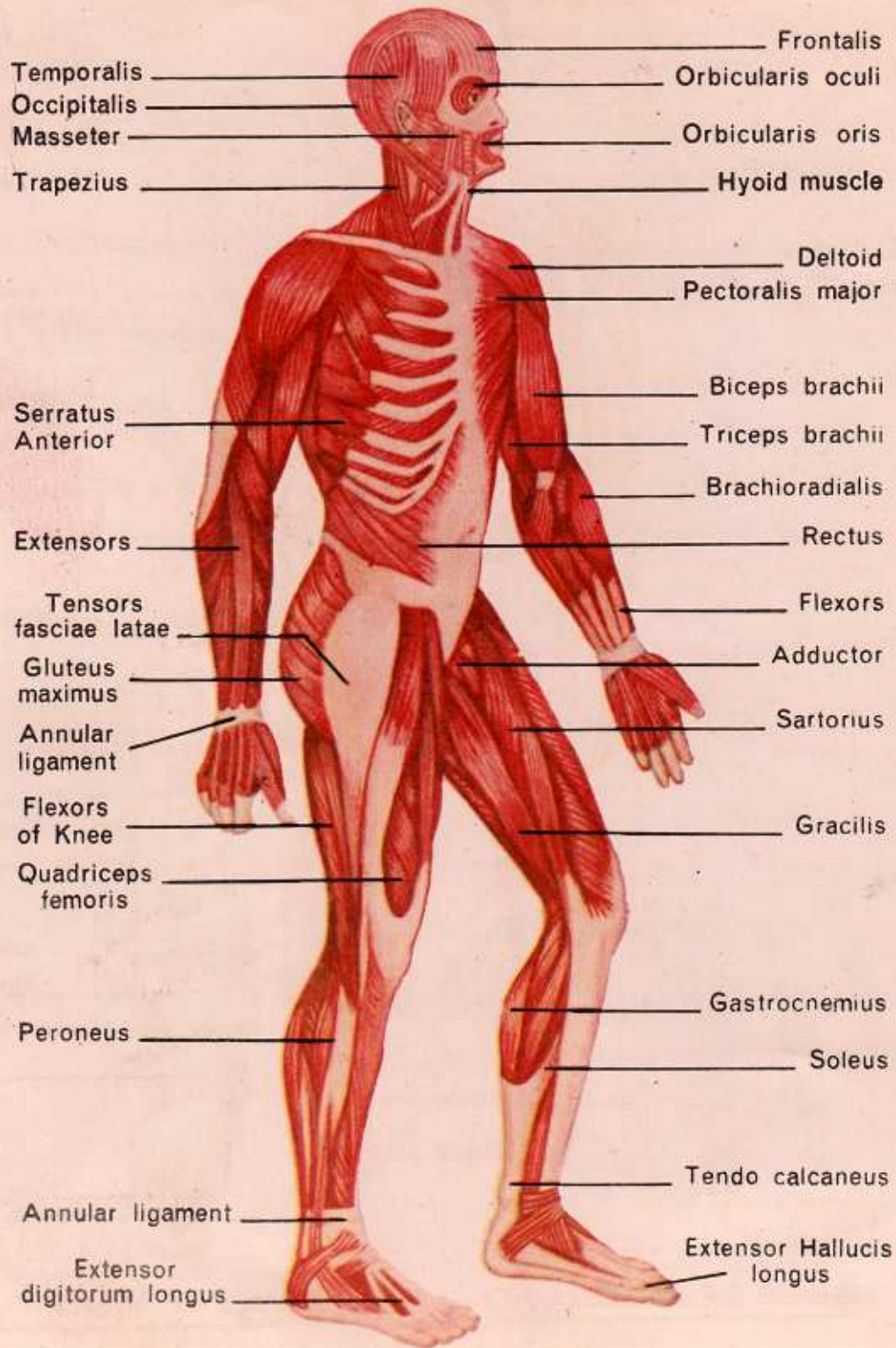

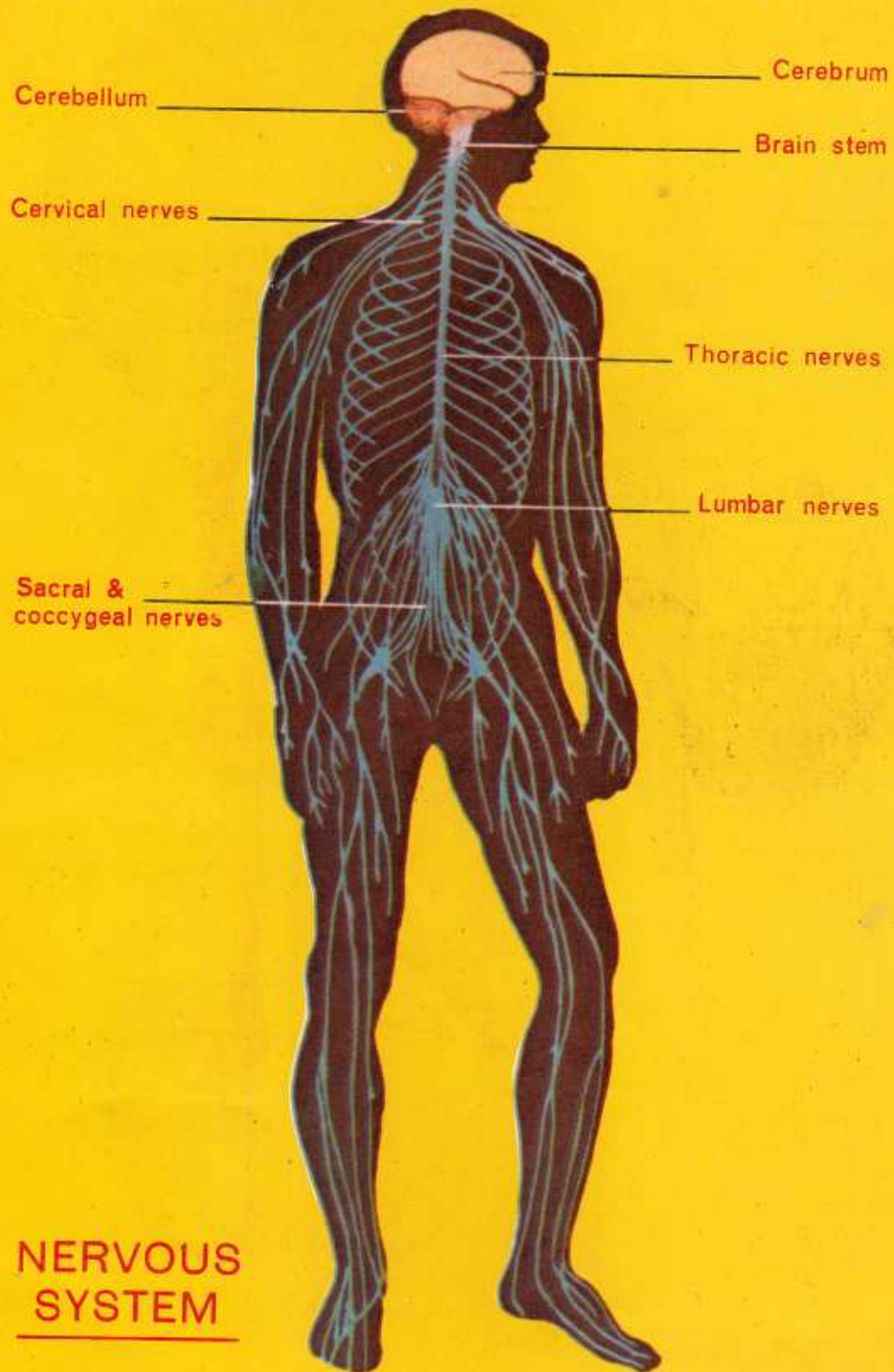

THE BRAIN



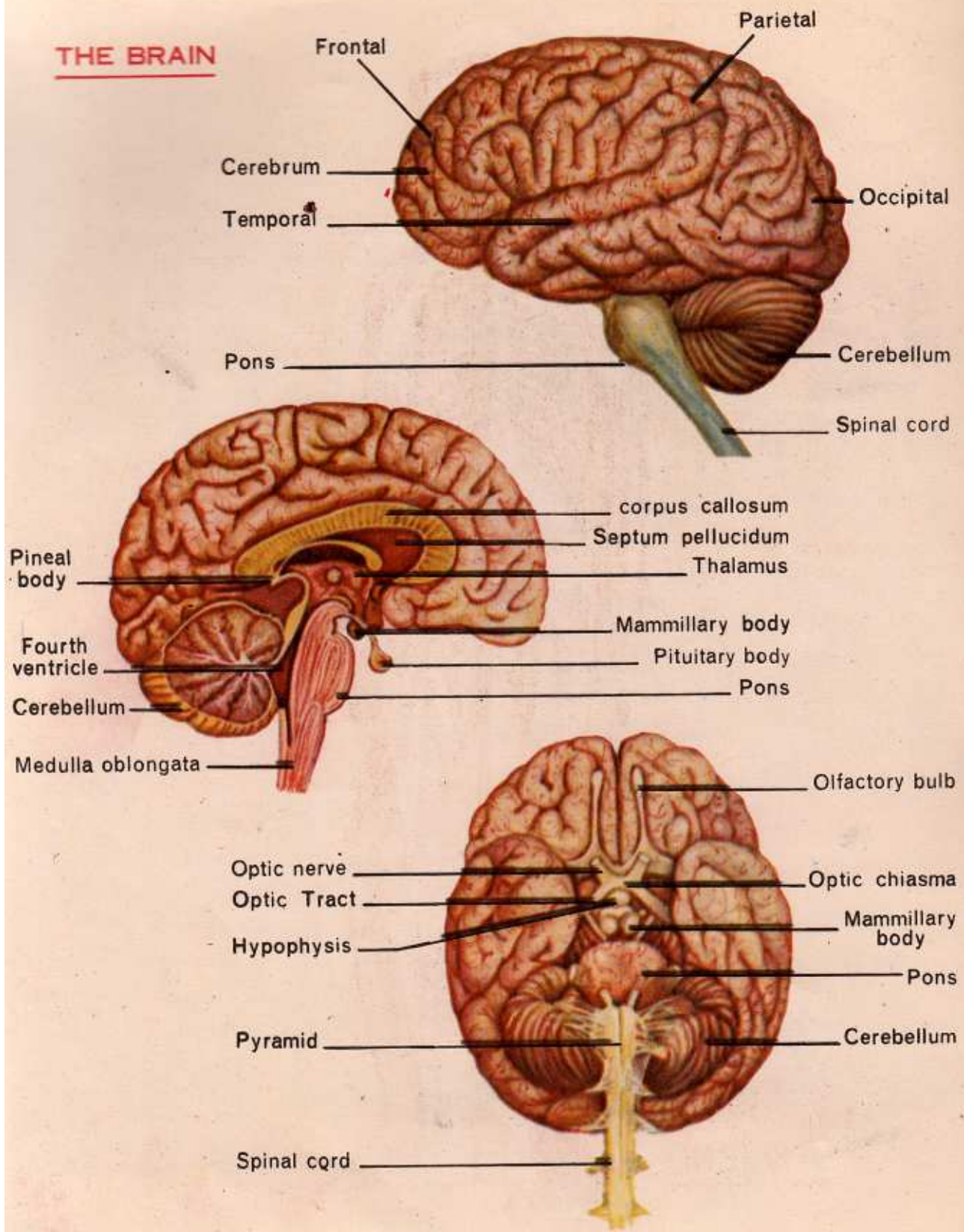

CIRCULATORY SYSTEM



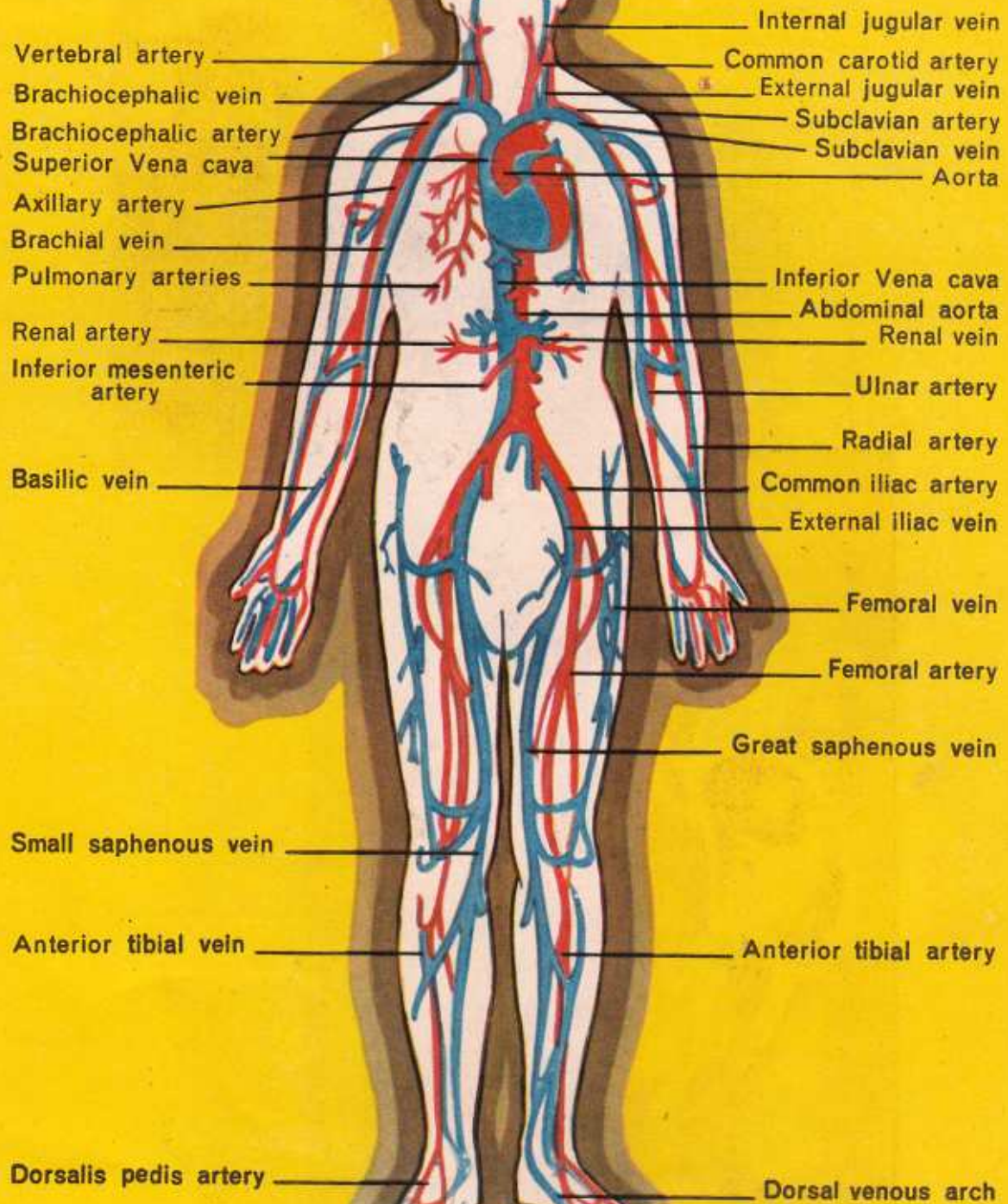

THE HEART



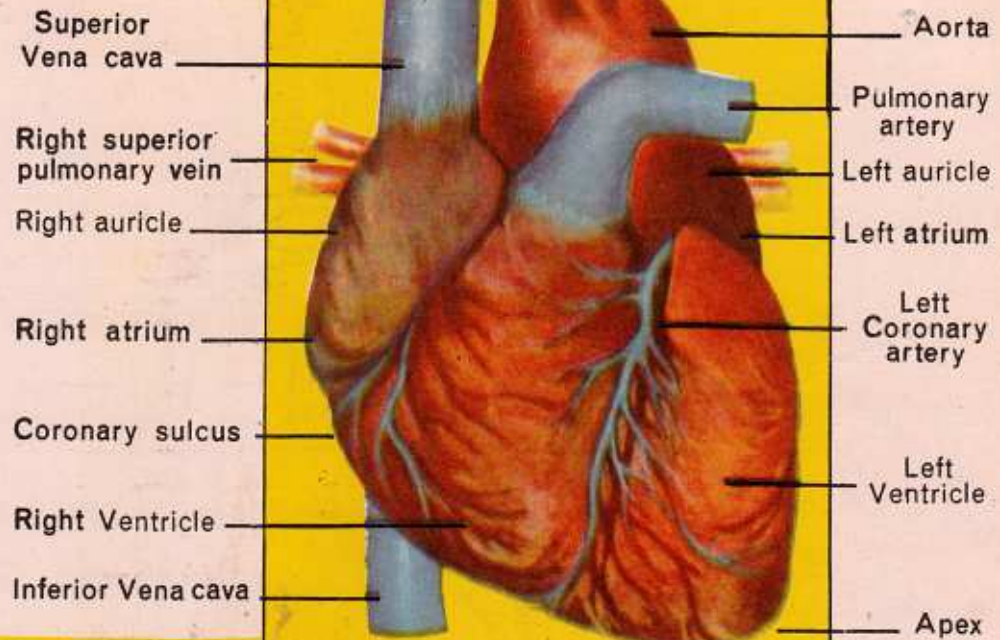

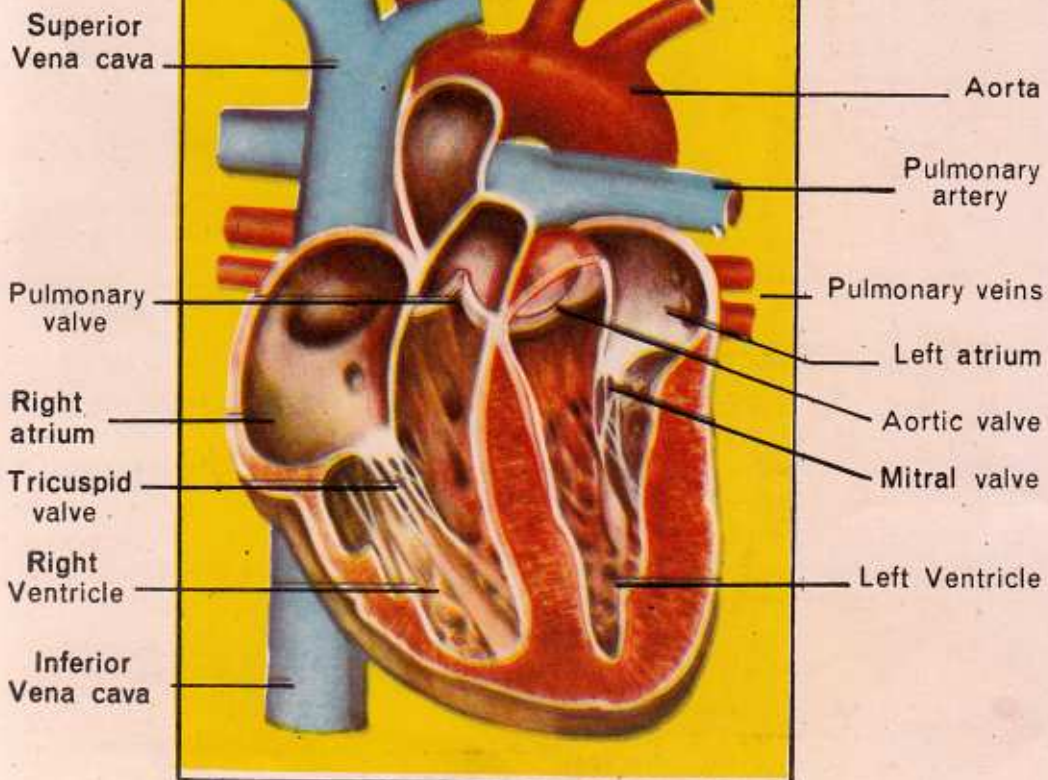

RESPIRATORY SYSTEM

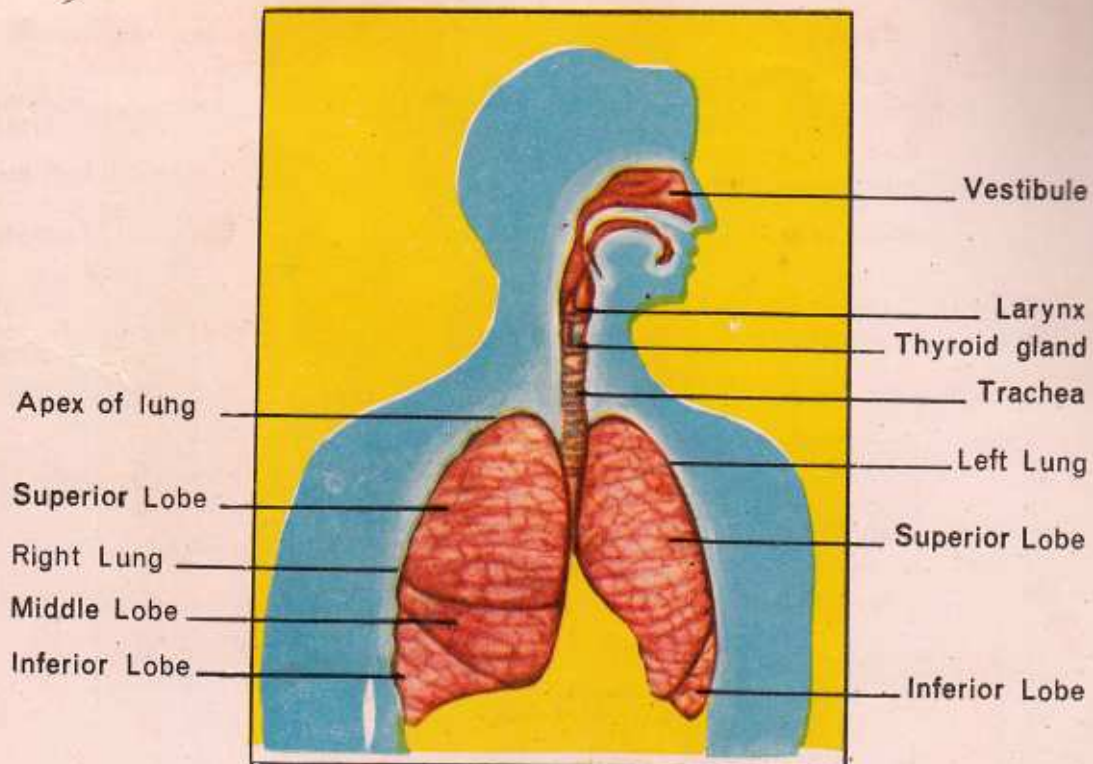

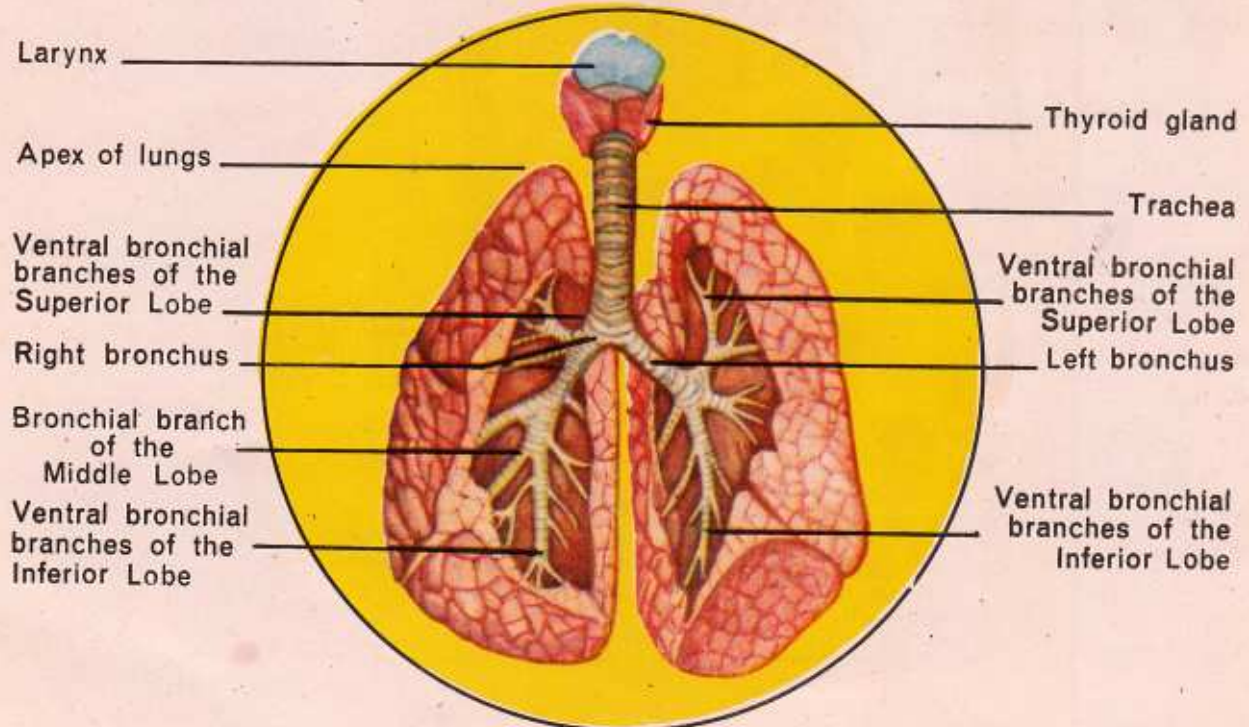

L. S. Section of NOSE, MOUTH AND PHARYNX



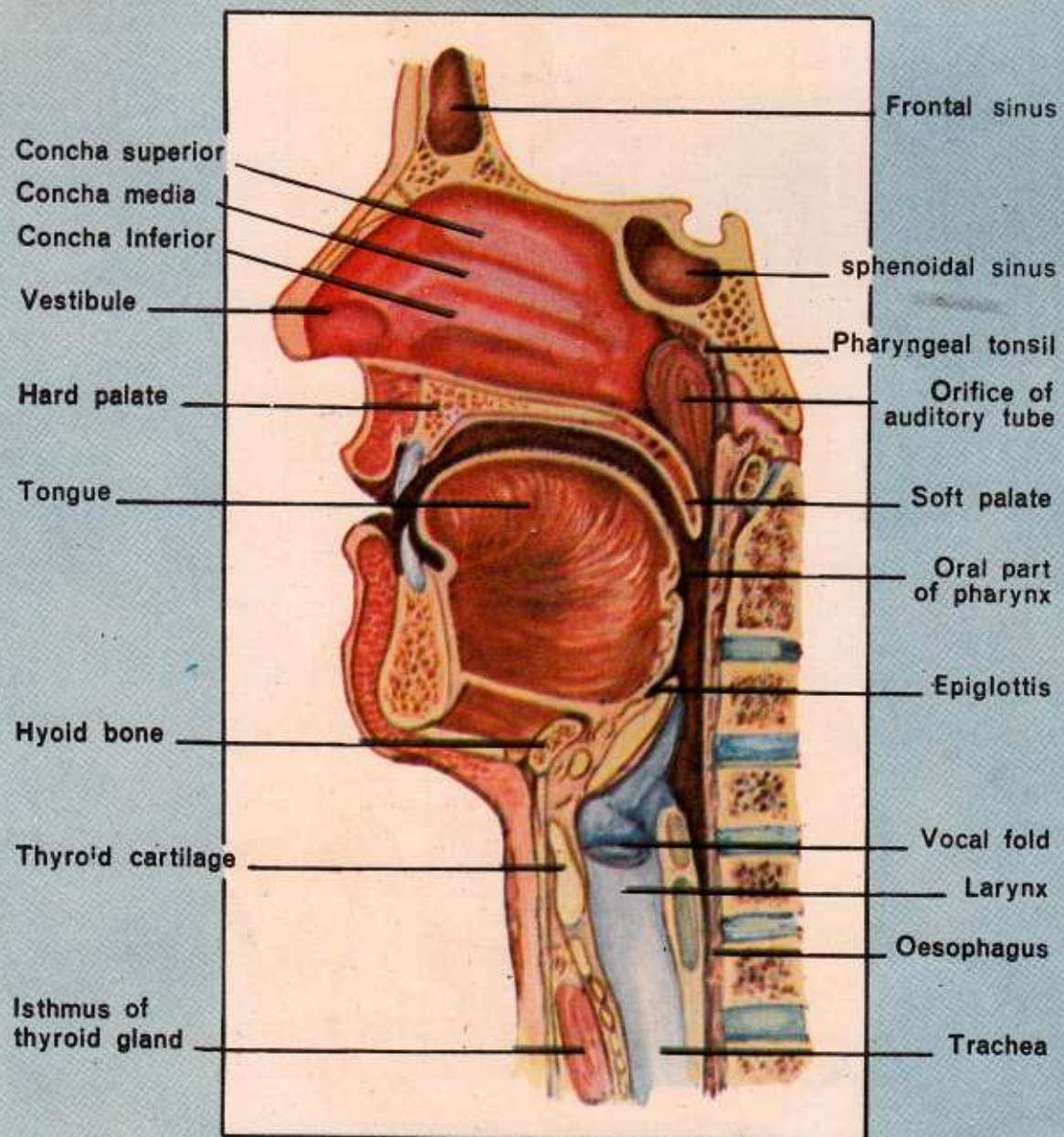

DIGESTIVE SYSTEM



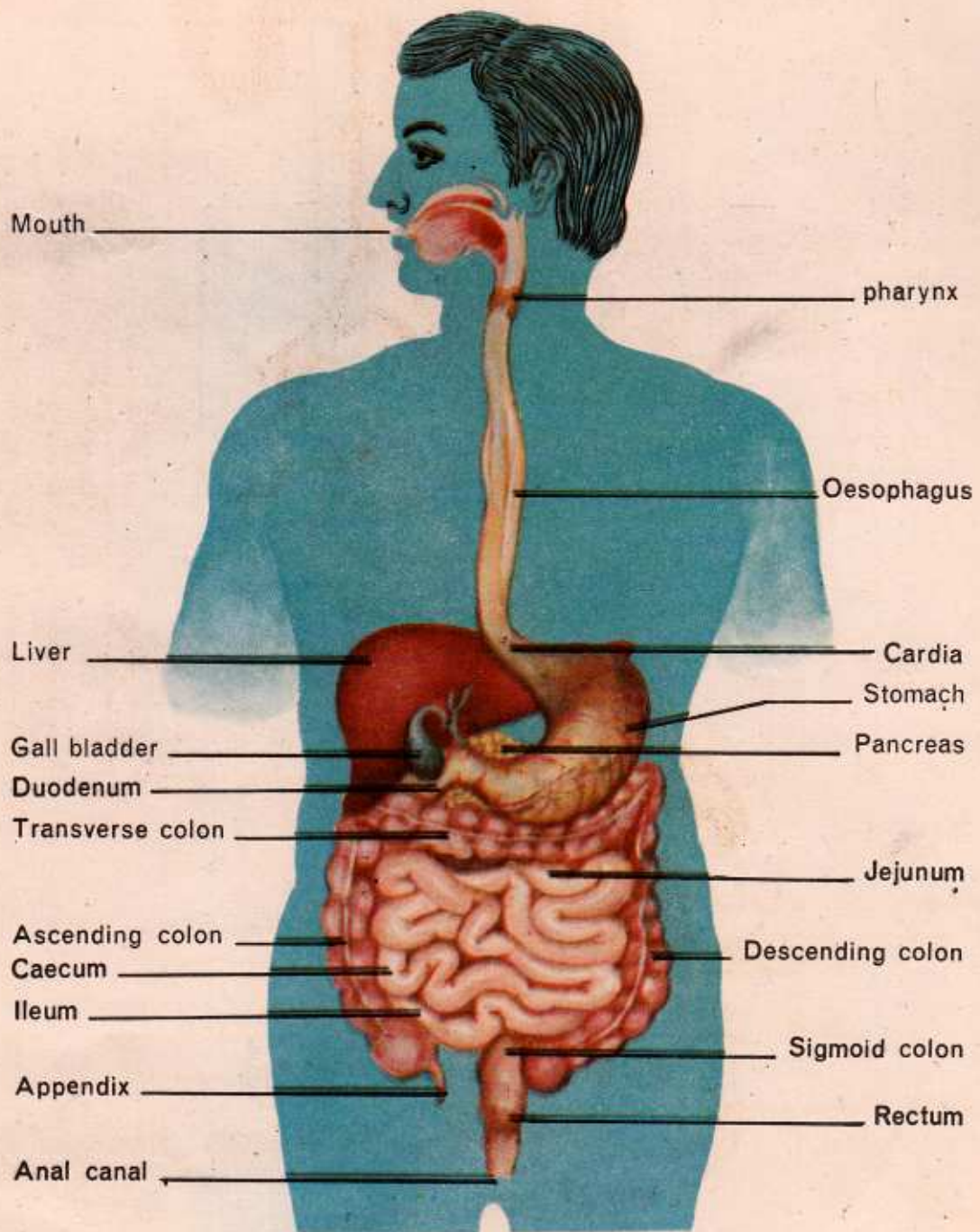

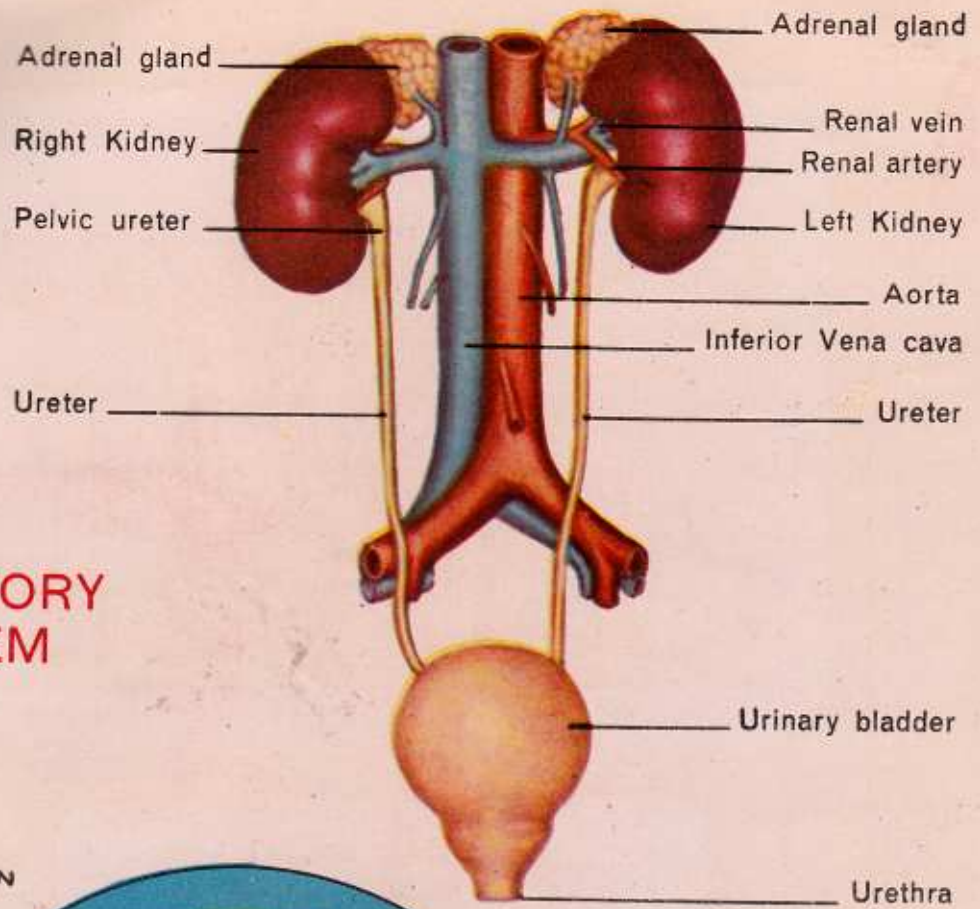

EXCRETORY SYSTEM

CROSS SECTION OF KIDNEY



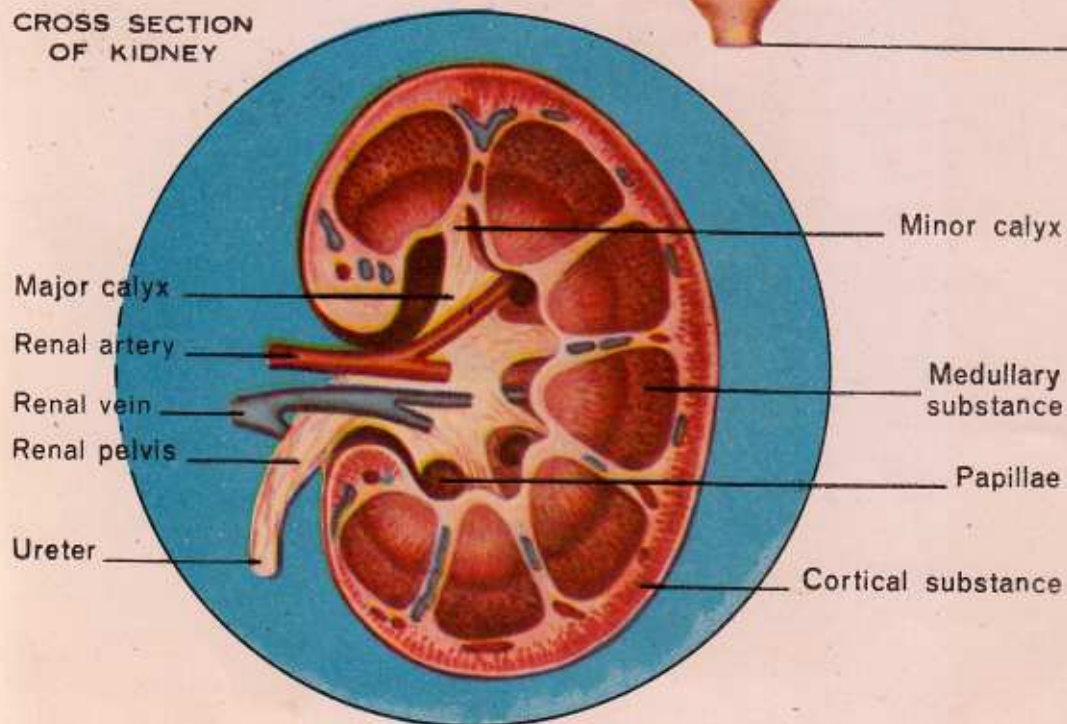

SKIN (HISTOPATHOLOGICAL SECTION)



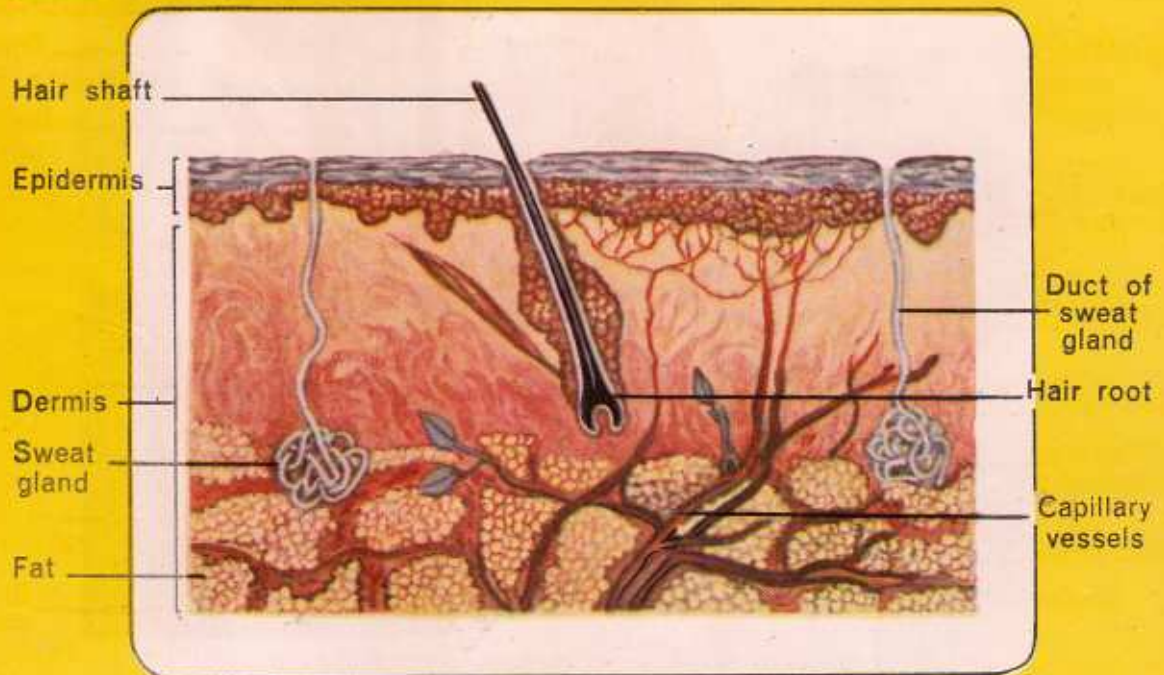

HAIR



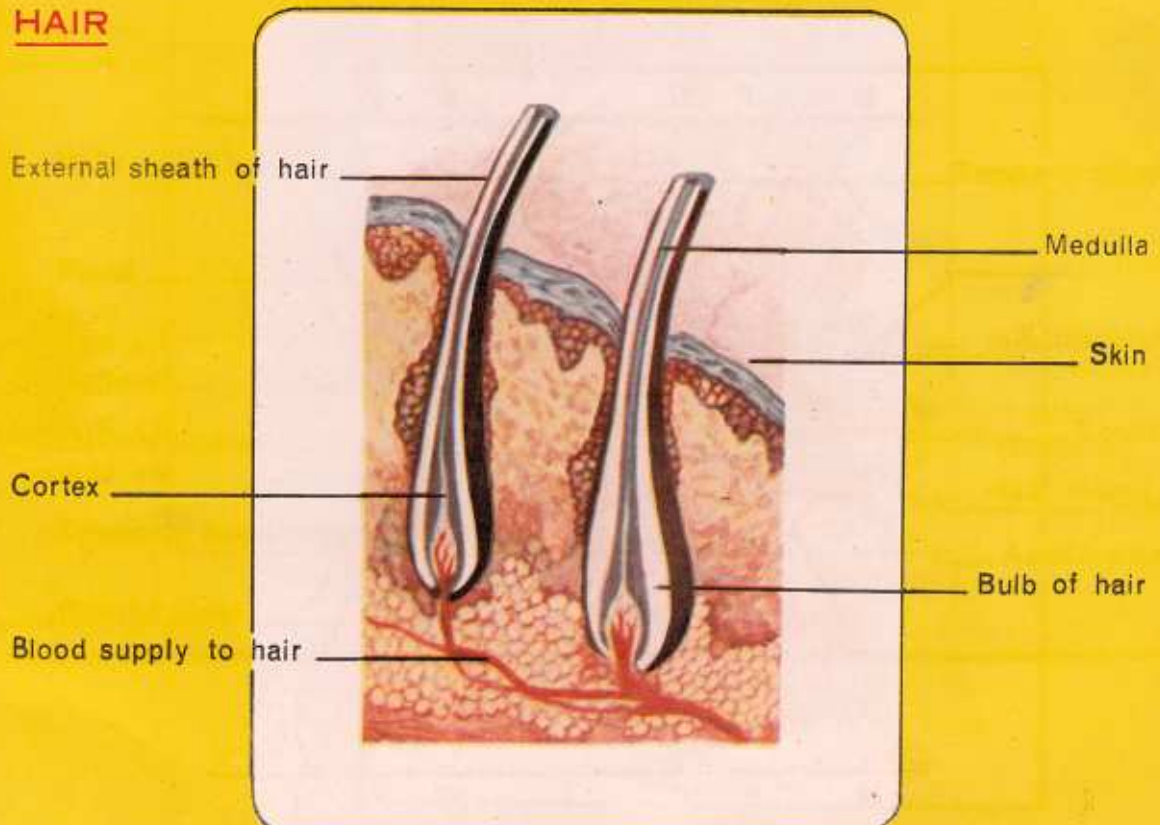

TONGUE

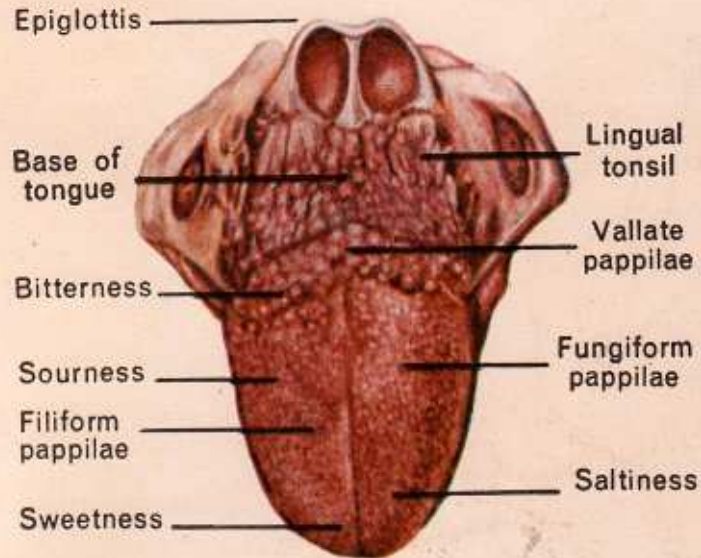

TOOTH



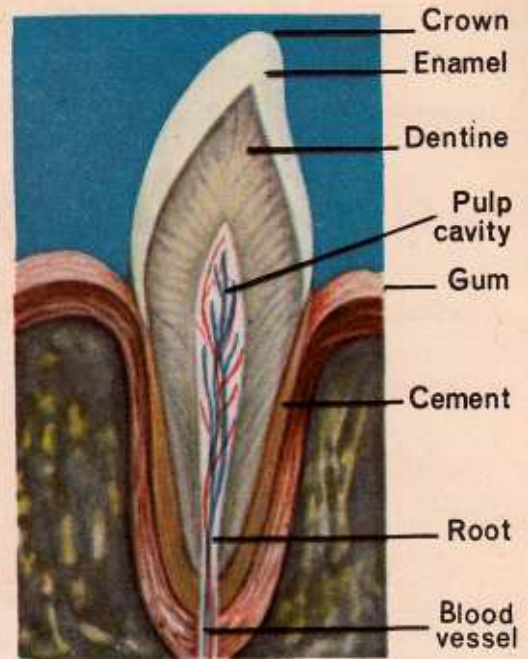

PERMANENT TEETH



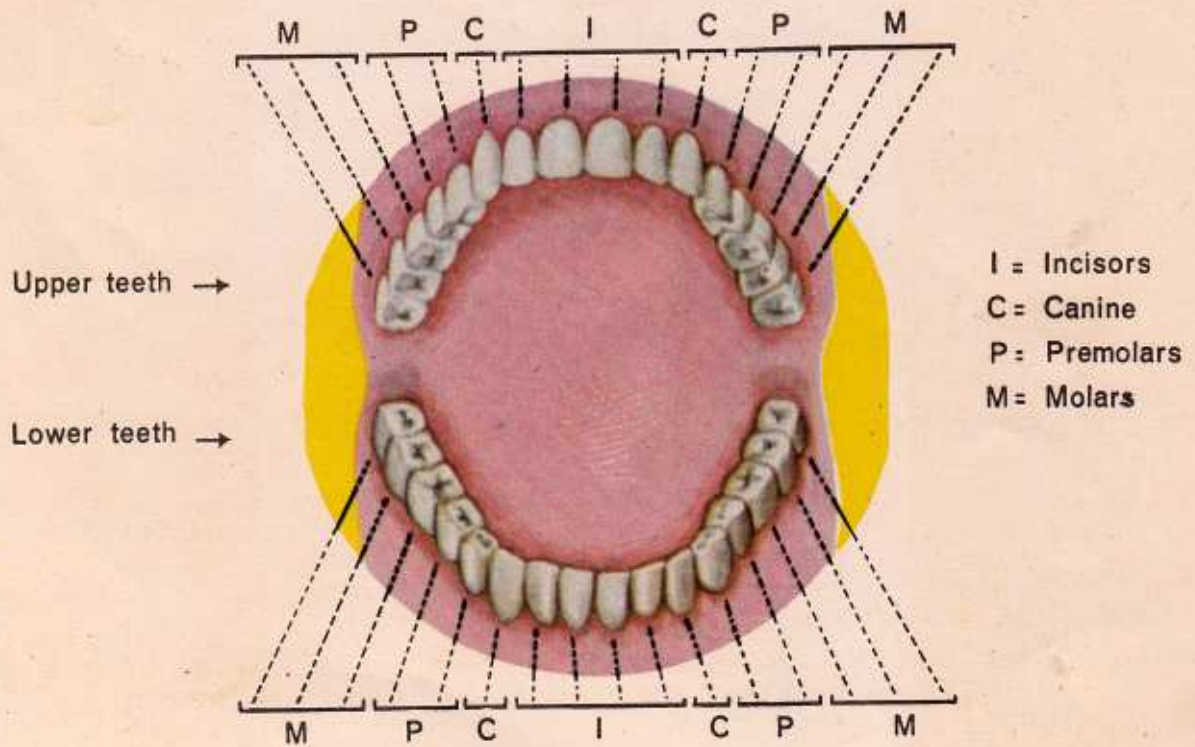

EYE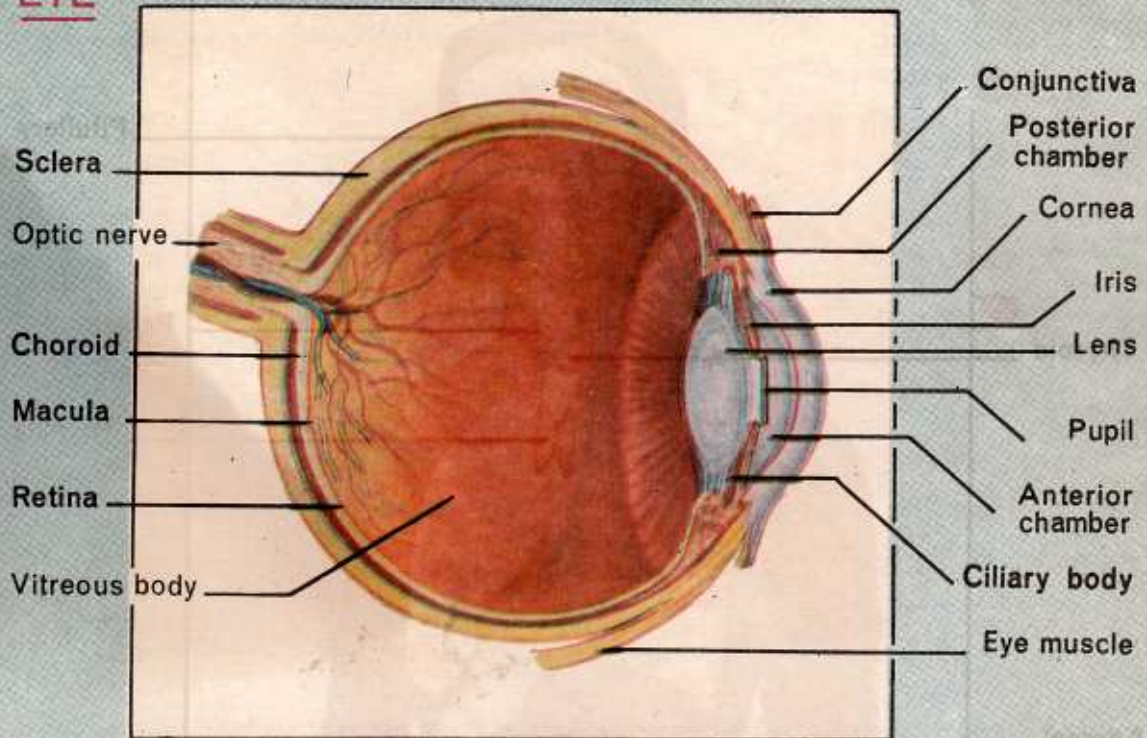 EAR

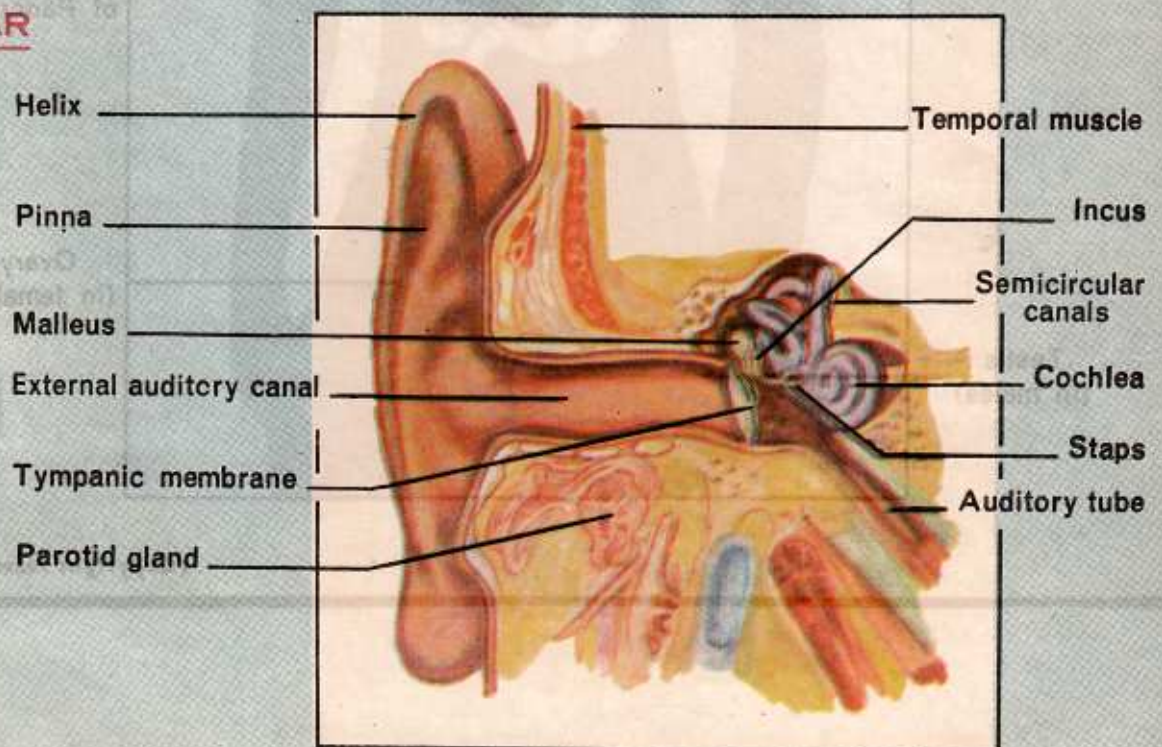

**ENDOCRINE
GLANDS**

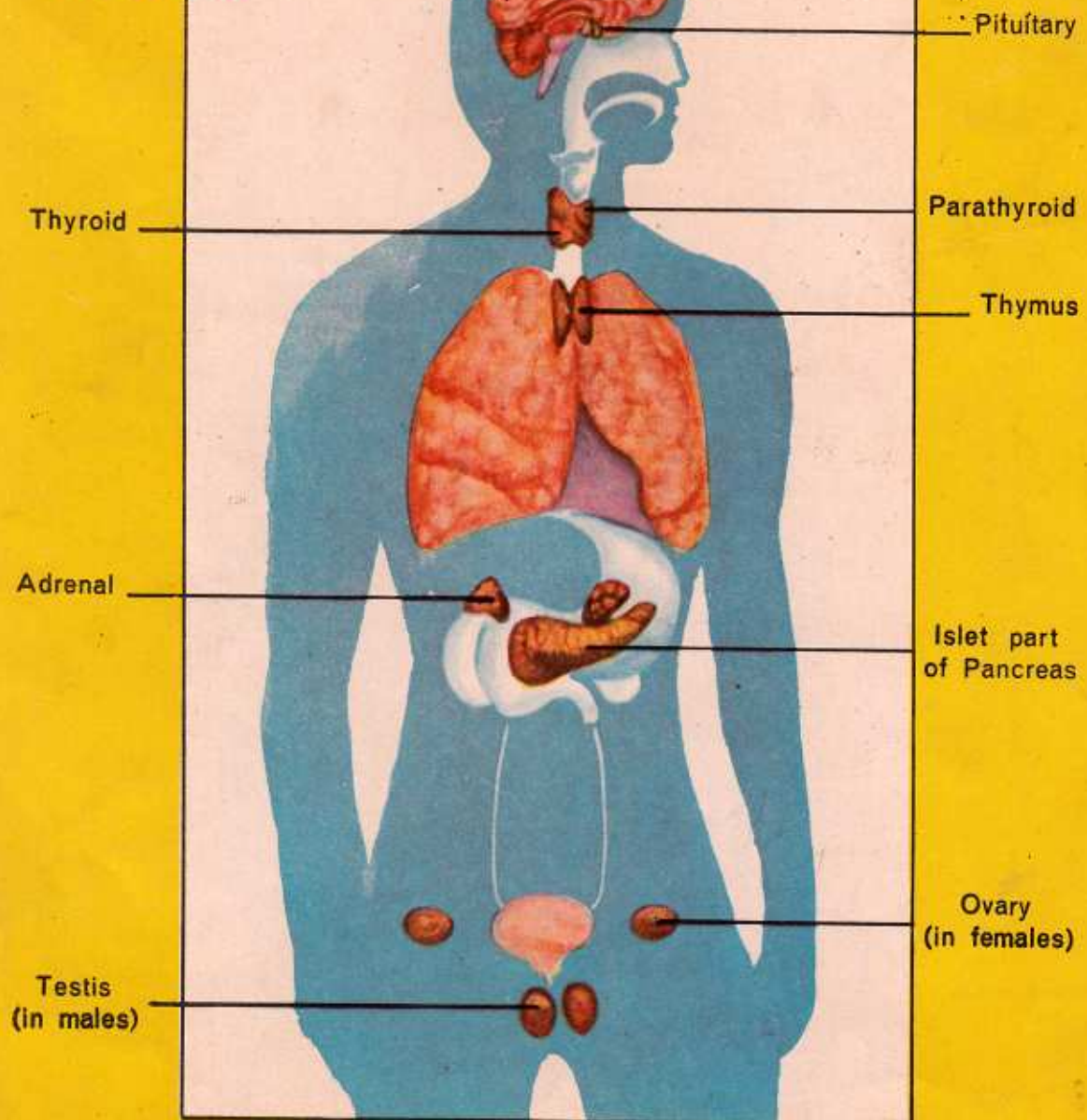

(Copyright reserved)